

- Harvey, W. R. (1975) ... thesis presented to Assam Agricultural University, Guwahati.
- Kramer, C. Y. (1957) ... Least squares analysis of data with unequal subclass numbers. *A. R. S. USDA* 20 : 8.
- Mehla, R.K. and Mishra, R.R. (1980) ... *Biometrics*, 13 : 13.
- Raja, C.A.R. and Mukundan, G. (1974) ... *Indian J. Dairy Sci.*, 33 : 411.
- Sarma, H.K., Sarmah, P.C., Thakuria, K., Bora, H.P., Mohan, M. and Pant, K.P. (1982) ... *Kerala J. Vet. Sci.*, 4 : 165.
- Singh, R.N. and Acharya, R.M. (1980) ... *Dairy Guide*, 4 : 43.
- Sinha, N.K. and Sahni, K.L. (1982) ... *Central Sheep and Wool Research Institute, Avikanagar, India, Annual Report, 1979* : 61.
- ... *Vet. Res. J.*, 5 : 7.

Publications Received

A Study on Trend and Seasonal Variation in Egg Prices in Madras City : Research Report / A.H. Econ. / 16 : By K.N. Selvakumar and R. Prabakaran. 1991. Pages 28;

Livestock Production in Tamil Nadu: Current Trend - Research Report / A.H. Econ. / 17 : By K.N. Selvakumar and R. Prabakaran. 1992. Pages 29;

Goat Production in Tamil Nadu - Current Status, Problems and Prospects - Research Report / A.H. Econ. / 18 : By R. Prabakaran and M. Thirunavukkarasu, 1992. Pages 32 and

Compositional changes in Livestock Population of Tamil Nadu : By R. Prabakaran and M. Thirunavukkarasu. 1992. Pages 14.

Published by the Department of Animal Husbandry Economics, Madras Veterinary College, Tamil Nadu Veterinary and Animal Sciences University, Madras - 600 007. Price : not quoted.

Pet India - The Exclusive Journal for Canine and Pet Lovers : Monthly (Vol. 1., No. 1, March 1995. Pages 36). Editor and publisher : Dr. B.C. Ramakrishna, No. 630, 17th A, Main, 6th Block, Koramangala, Bangalore - 560 095. Annual Subscription : Rs. 250/-; Foreign US. \$200/-

A NOTE ON MICROSCOPIC ANATOMY OF THE SKIN OF THE GREAT INDIAN RHINO CALF (*RHINOCEROS UNICORNIS*)

C.C. Bordoloi and G. Baishya¹

Department of Anatomy and Histology,
College of Veterinary Science,

Assam Agricultural University, Khanapara, Guwahati - 781 022

The present study records the main histomorphological characteristics of skin of the great Indian one-horned rhino, found in Assam forests.

Small tissue pieces of skin from the head and facial regions of a one year-old male rhino calf, were collected from the State Zoo-cum-Botanical Garden, Guwahati. These were processed for paraffin sectioning and subsequently stained by Mayer's H. & E., Mallory's method, Hart's method and Gomori's method for different connective tissue fibers (Luna, 1968).

The skin of rhino calf was composed of epidermis, dermis and subcutaneous layers as was reported in other domestic animal species (Dellmann and Brown, 1987). The microscopic ridges and folds of skin was similar to that of the African black rhino (Bhayani *et al.*, 1991). The average thickness of the skin of rhino calf was found to be 2486.0 μ m while that of the epidermis, dermis, reticular and papillary layers revealed 338.8 μ m, 2147.2 μ m, 453.2 μ m and 1694.0 μ m, respectively. The skin thickness of the African black rhino was reported to be about 2.0cm

(Bhayani *et al.*, *loc.cit.*) and that of the Indian one-horned rhino to be 1.0 to 1.9 cm (Bhattacharya *et al.*, 1989). The papillary and reticular layers of the dermis were distinct and the former was recorded to be 252.55 ± 16.07 μ m thick in the African black rhinoceros (Bhayani *et al.*, *loc.cit.*).

The epidermis of rhino calf consisted of five distinct layers viz., stratum corneum, stratum lucidum, stratum granulosum, stratum spinosum and *stratum basale* with their average thickness of 89.1 μ m, 8.8 μ m, 19.8 μ m, 163.9 μ m and 19.8 μ m, respectively. The stratum corneum exhibited stratified squamous epithelium with less keratinization and the cells of stratum basale revealed prominent basement membranes. The presence of five different layers of epidermis of Indian rhino calf was in agreement with that of the African black rhino. However, the stratum corneum revealed more thickness of 151.45 ± 14.73 μ m than that of the great Indian rhino (Bhayani *et al.*, *loc.cit.*).

The papillary layer of rhino skin demonstrated very prominent dermal papillae (Fig.1) with numerous prominent blood

1. Assoc. Prof., Department of Anatomy & Histology, Lakhimpur College of Veterinary Science, AAU, Azad

Fig. 1. Photomicrograph of skin of rhino calf, showing epidermis, dermis and well developed dermal papillae. (H & E)



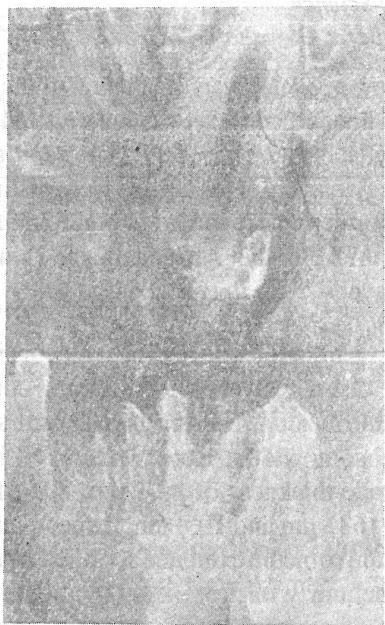

vessels. The much thicker reticular zone mainly exhibited presence of dense irregular collagenous bundles. These findings agreed with that of Bhayani *et al.* (*loc.cit.*) in African black rhino. These however, might served to increase more surface contact with the epidermis (Banks, 1981) and to loose heat load as had been stated for buffalo (Majeed *et al.*, 1975).

A large number of sebaceous glands and secretory portions of sweat glands were observed in the reticular zone of rhino skin. Cross sections of hair follicle with prominent

Fig. 2. Photomicrograph of skin of rhino calf, showing cross section of hair follicle along with prominent sebaceous gland in the reticular layer. (Gomori's method for reticulum)



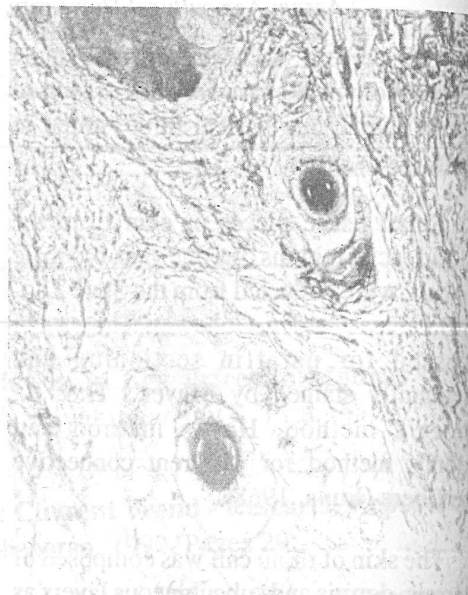

sebaceous gland was marked (Fig.2). These hair follicles were rudimentary in nature. The bundles of smooth muscle fibers, arranged circularly, were the main feature in the deeper part of this reticular zone. The presence of sebaceous glands, sweat glands and hair follicles in the Indian rhino showed similarity to that of the African black rhino (Bhayani *et al.*, *loc.cit.*).

Acknowledgement : The authors are grateful to the Forest Department, Govt. of Assam for help and co-operation.

References :

- Banks, W.J. (1981) ... Applied veterinary Histology, 1st ed., Williams & Wilkins, Baltimore.
- Bhattacharya, M., Chakraborty, A., Baishya, G., Mukit, A. and Dey, S.C. (1989) ... Morphochemical studies on the skin of Indian one-horned rhinoceros (*Rhinoceros unicornis*). Paper read during XIII Federative International Congress of Anatomy at Rio De Janeiro, Brazil.
- Bhayani, D.M., Ghodasara, D.J., Panchal, K.M. and Vyas, Y.L. (1991) ... Histological study of the skin of the African black rhinoceros. Abstracts, International Seminar on Vet. Medicine in wild and captive animals, No. 2.2 : 15.
- Dellmann, H.D. and Brown, E.M. (1987) ... Textbook of Veterinary Histology, 3rd ed., Lea & Febiger, Philadelphia.
- Luna, L.G. (1968) ... Manual of Histologic Staining Methods of the Armed Force Institute of Pathology, 3rd ed., McGrae-Hill Book Co., New York.
- Majeed, M.A., Naseem, B.C.M., Toor, M.A. and Khan, I.R. (1975) ... Estrattoda Rivista di Zootecniae Veterinarian, n., 6 : 519.

I.V.J. Press Fund

Liberal contributions towards I.V.J. Press Fund in the form of Cash, M.O., or D.D. drawn in favour of the Indian Veterinary Journal Press Fund Account payable at a bank in Madras are solicited.

Editor